Distale Tibiafraktur präoperativ

DVT •
multiplanare Ansicht

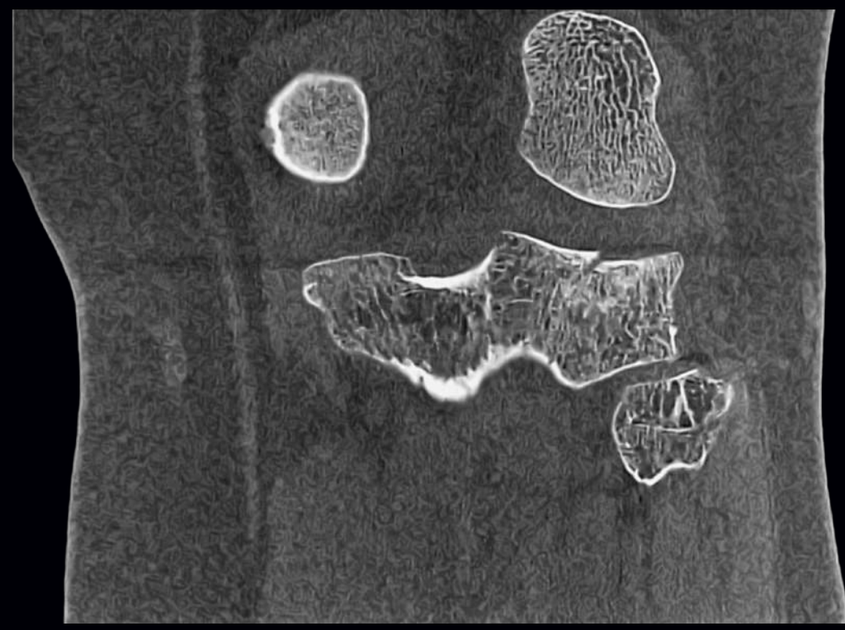

Koronaler Schnitt

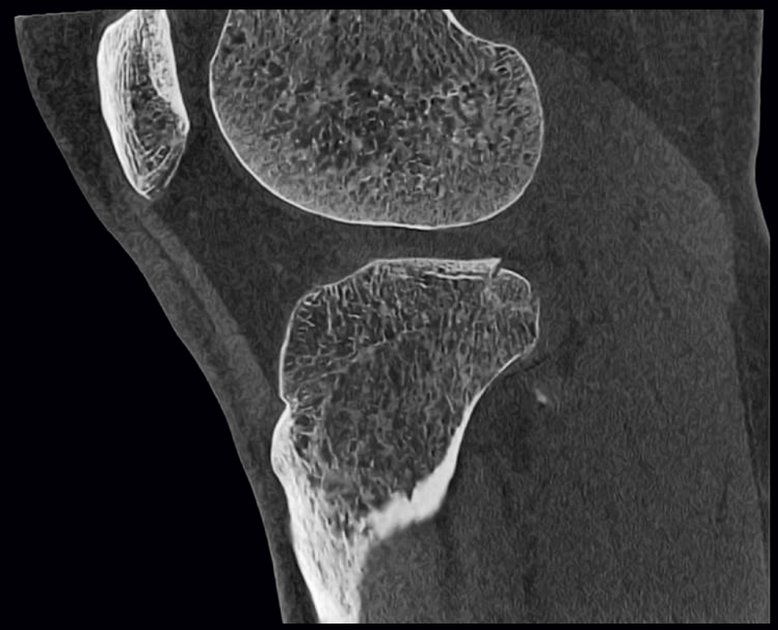

Sagittaler Schnitt

Axialer Schnitt

3-D-Rekonstruktion